THRIPURANENI SUBBARAO 14/12/2022 11:17:02

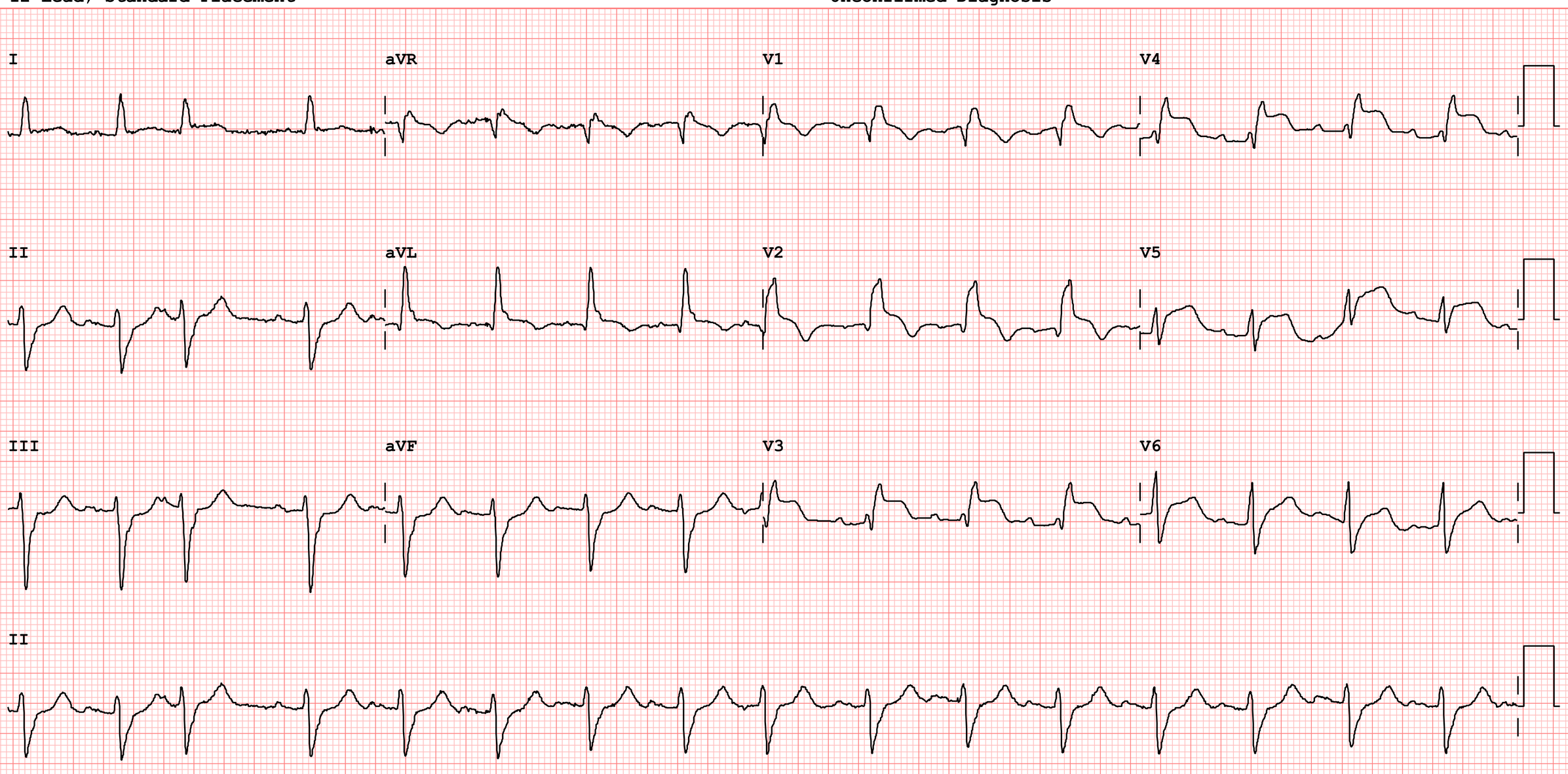
82 Years Male SRINIVASA HEART CENTRE,HNK,WGL.

Rate	95	. SINUS RHYTHM	normal P axis, V-rate 50- 99
RR	632	. ATRIAL PREMATURE COMPLEXES	SV complexes w/ short R-R intvls
PR	198	. IVCD, CONSIDER ATYPICAL RBBB	QRSd>120mS, terminal axis(90,270)
QRSD	142	. ANTEROLATERAL INFARCT, ACUTE (LAD)	ST >0.20mV, V2-V6,I,aVL
QT	392		
QTcB	493		
QTcF	457		
--AXIS--			
P	71		
QRS	-57		
T	71		

- ABNORMAL ECG -

>>> Acute MI <<<

12 Lead; Standard Placement Unconfirmed Diagnosis



Device: Speed: 25 mm/sec Limb: 10 mm/mV Chest: 10.0 mm/mV F 60~ 0.15-150 Hz 100B CL P?